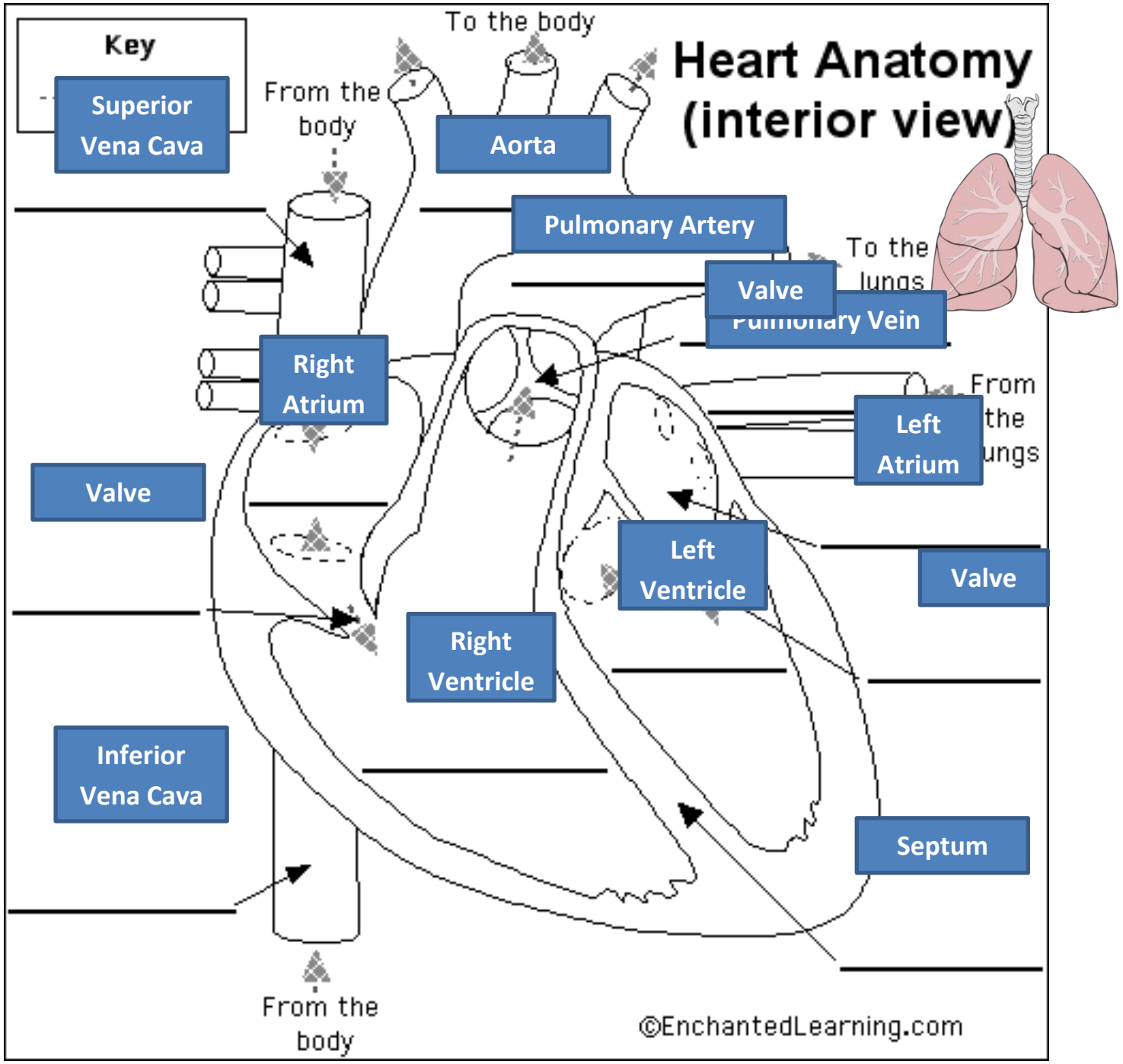

Key
Superior Vena Cava
To the body
From the body
Aorta
Heart Anatomy (interior view)
Pulmonary Artery
To the lungs
Valve
Pulmonary Vein
Right Atrium
From the lungs
Left Atrium
Valve
Left Ventricle
Valve
Right Ventricle
Inferior Vena Cava
Septum
From the body
©EnchantedLearning.com